# HUMAN ANATOMY IN PICTURES

By BEDAR A FIROZE M.Sc. B.Ed.

Illustrations : FIROZE

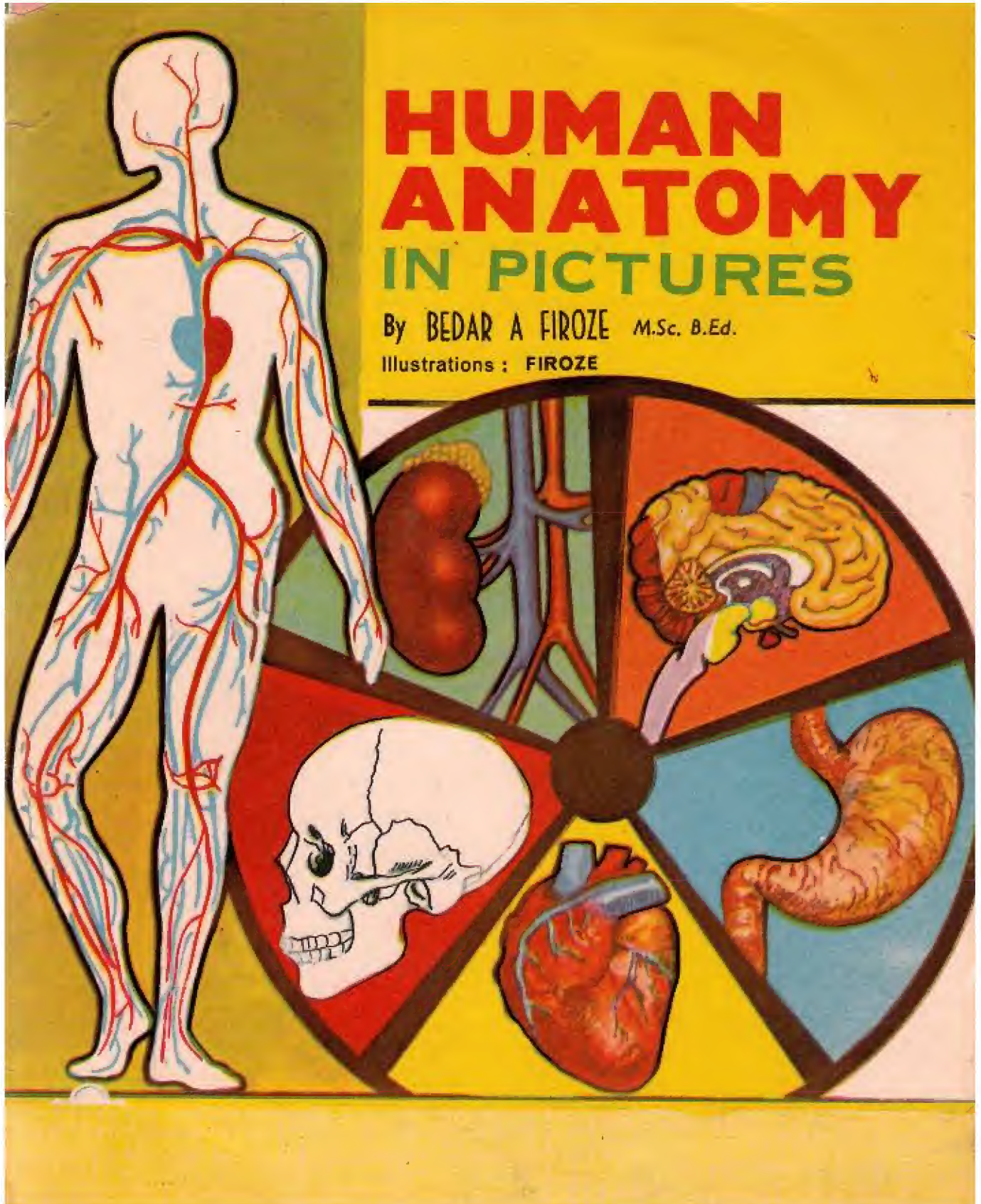

# SKELETON



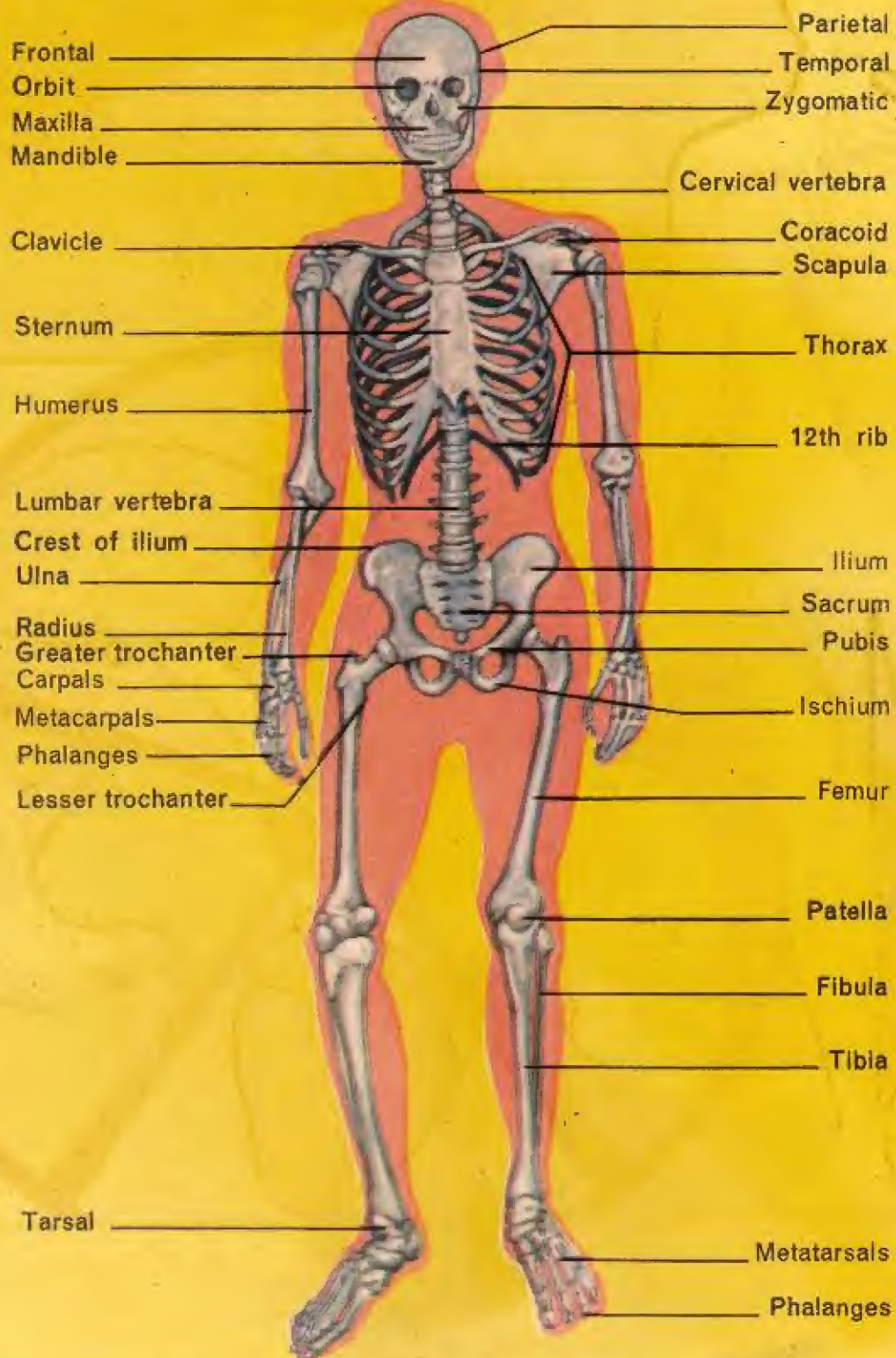

SKULL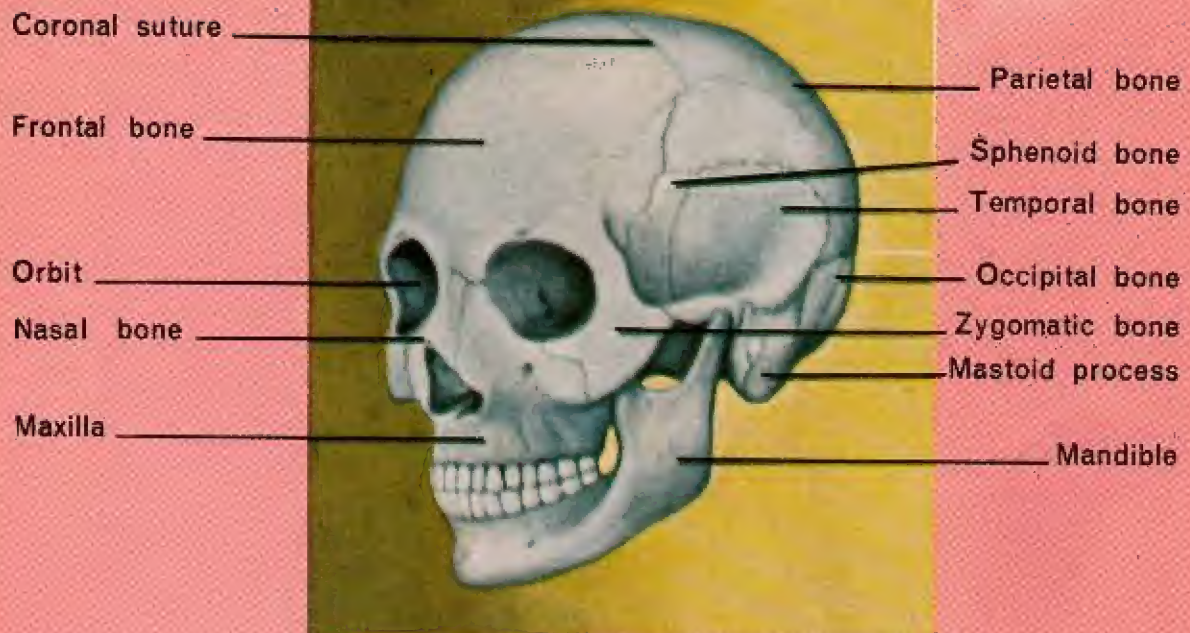 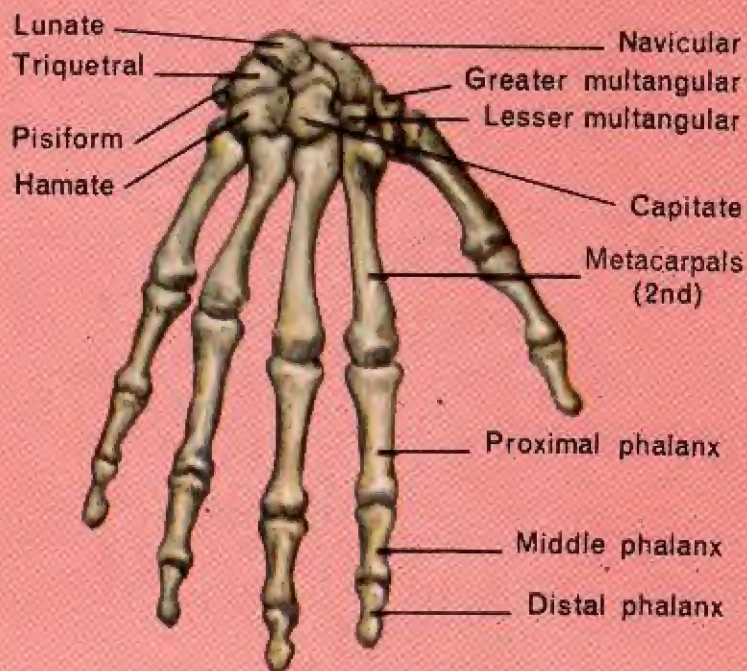 BONES OF RIGHT HAND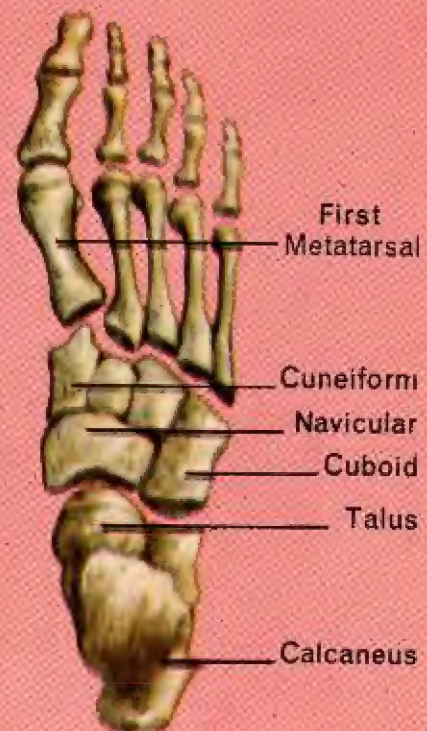 BONES OF RIGHT FOOT

# MUSCULAR SYSTEM

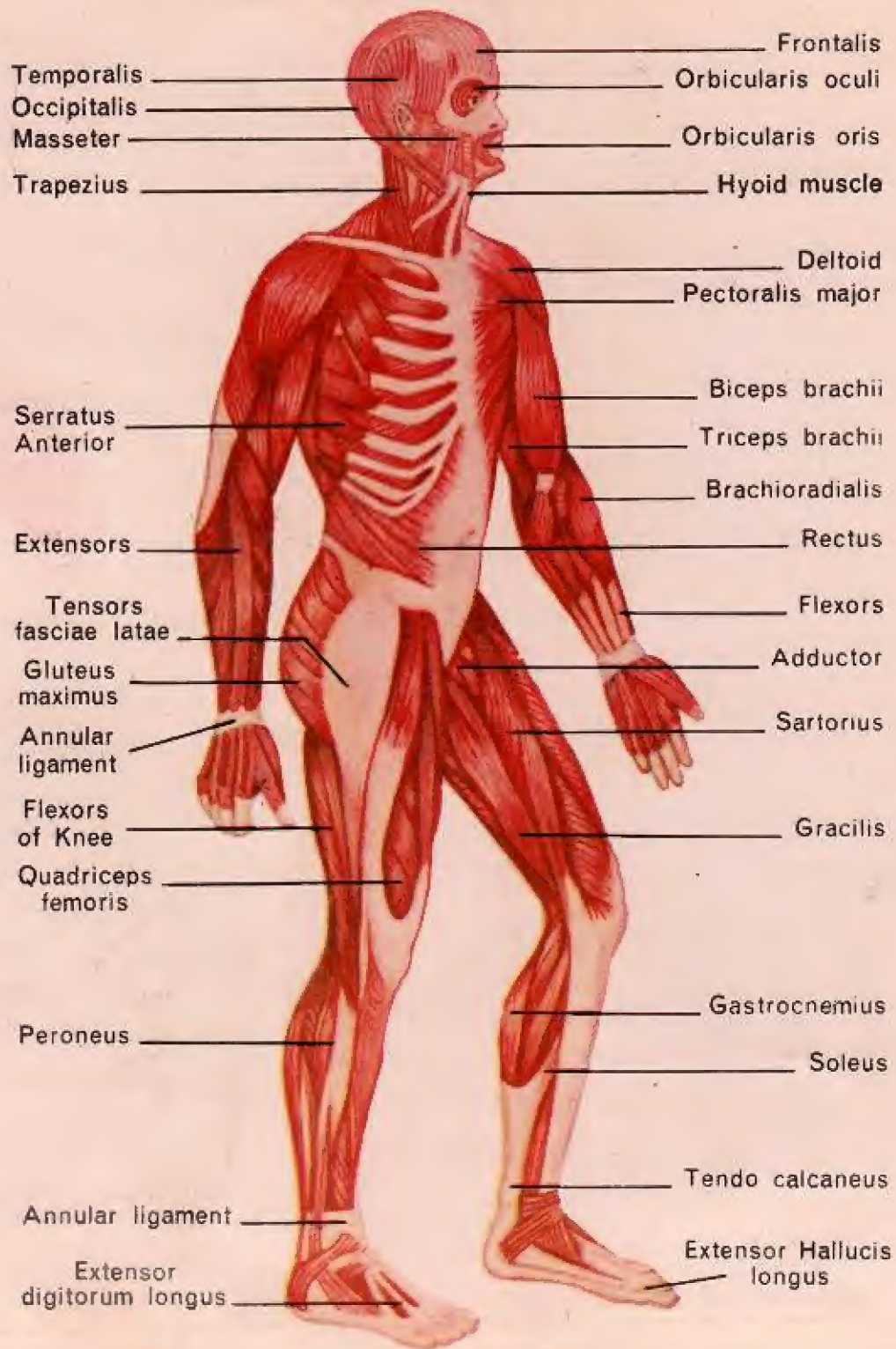

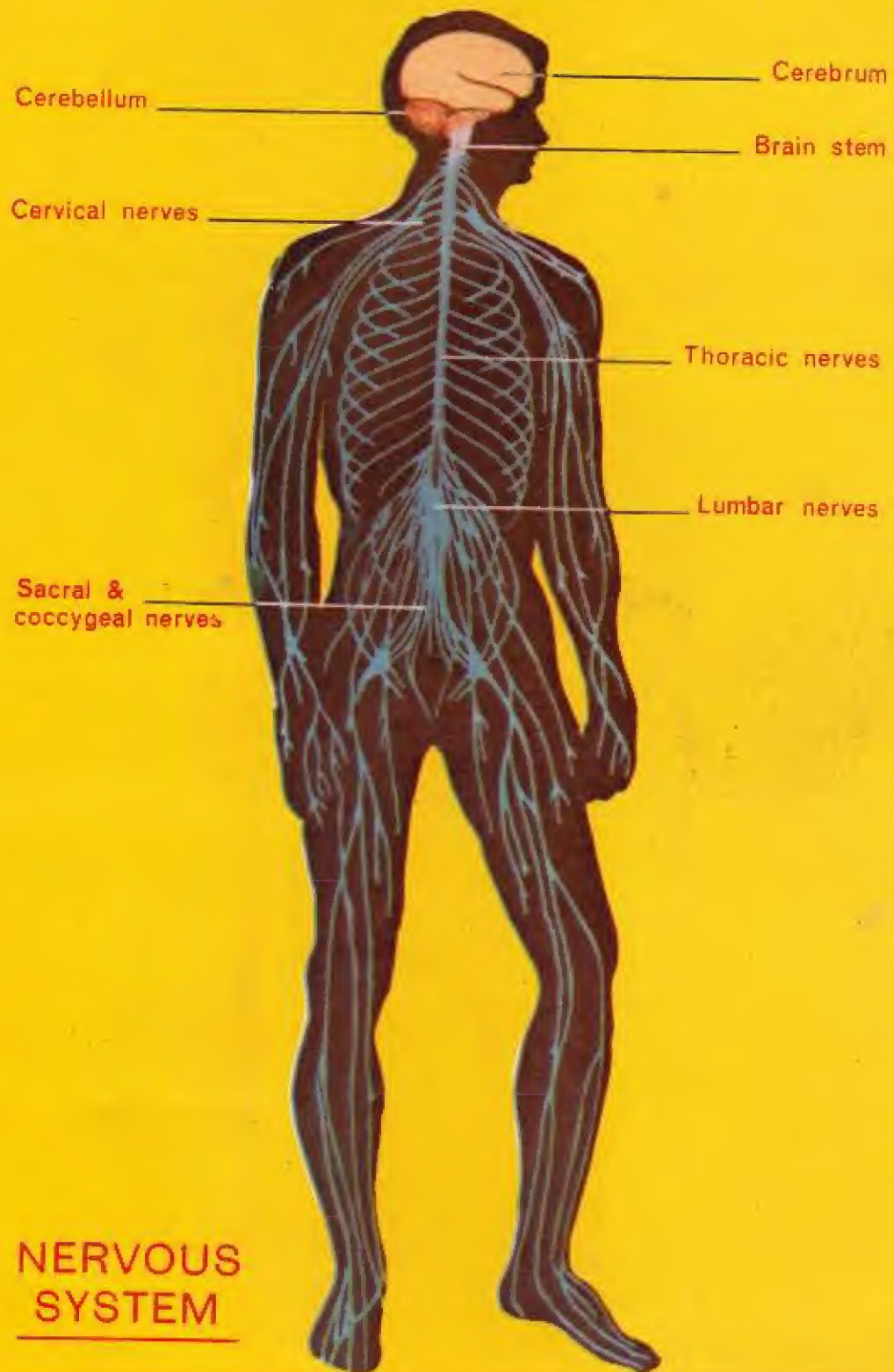

# THE BRAIN



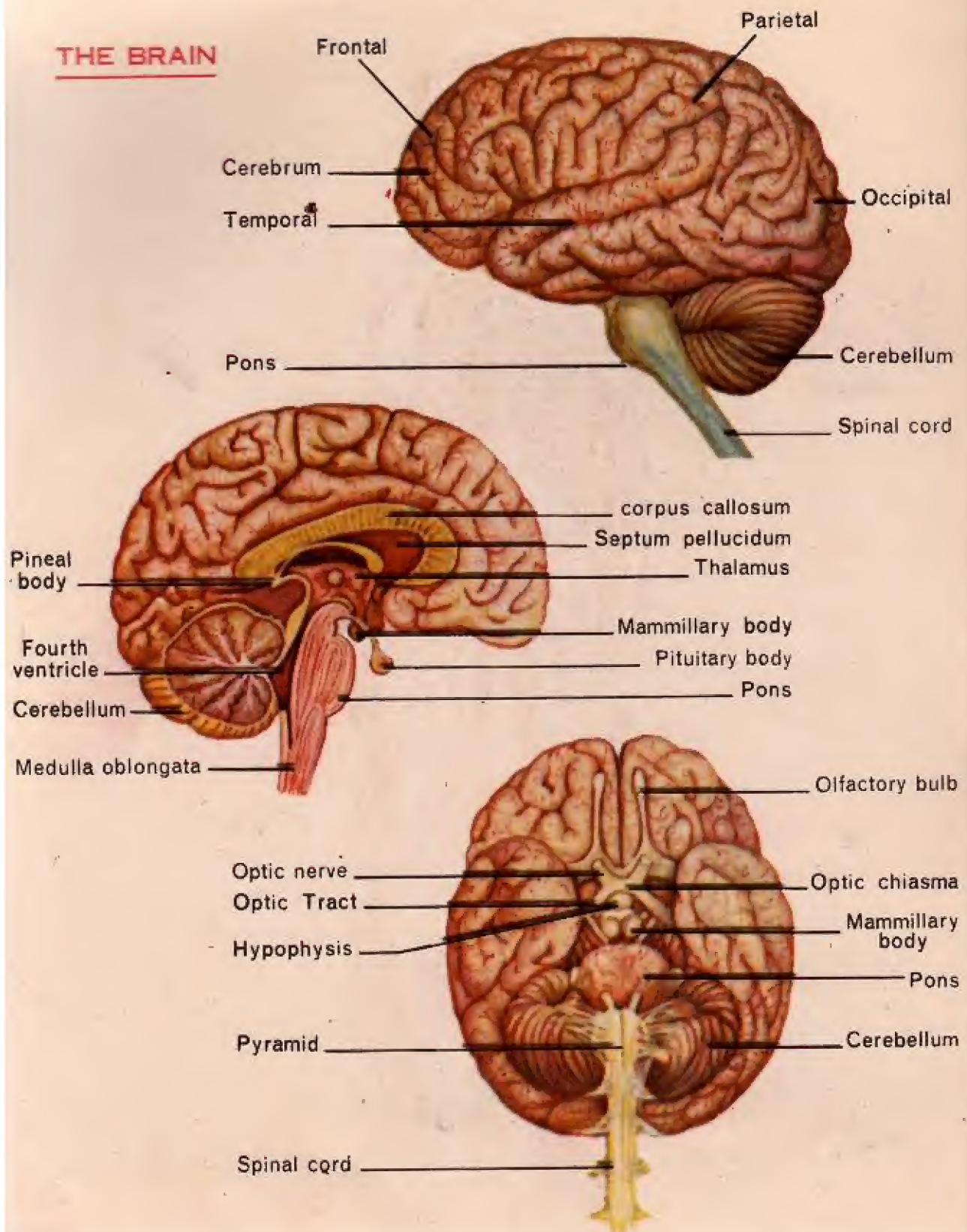

# CIRCULATORY SYSTEM



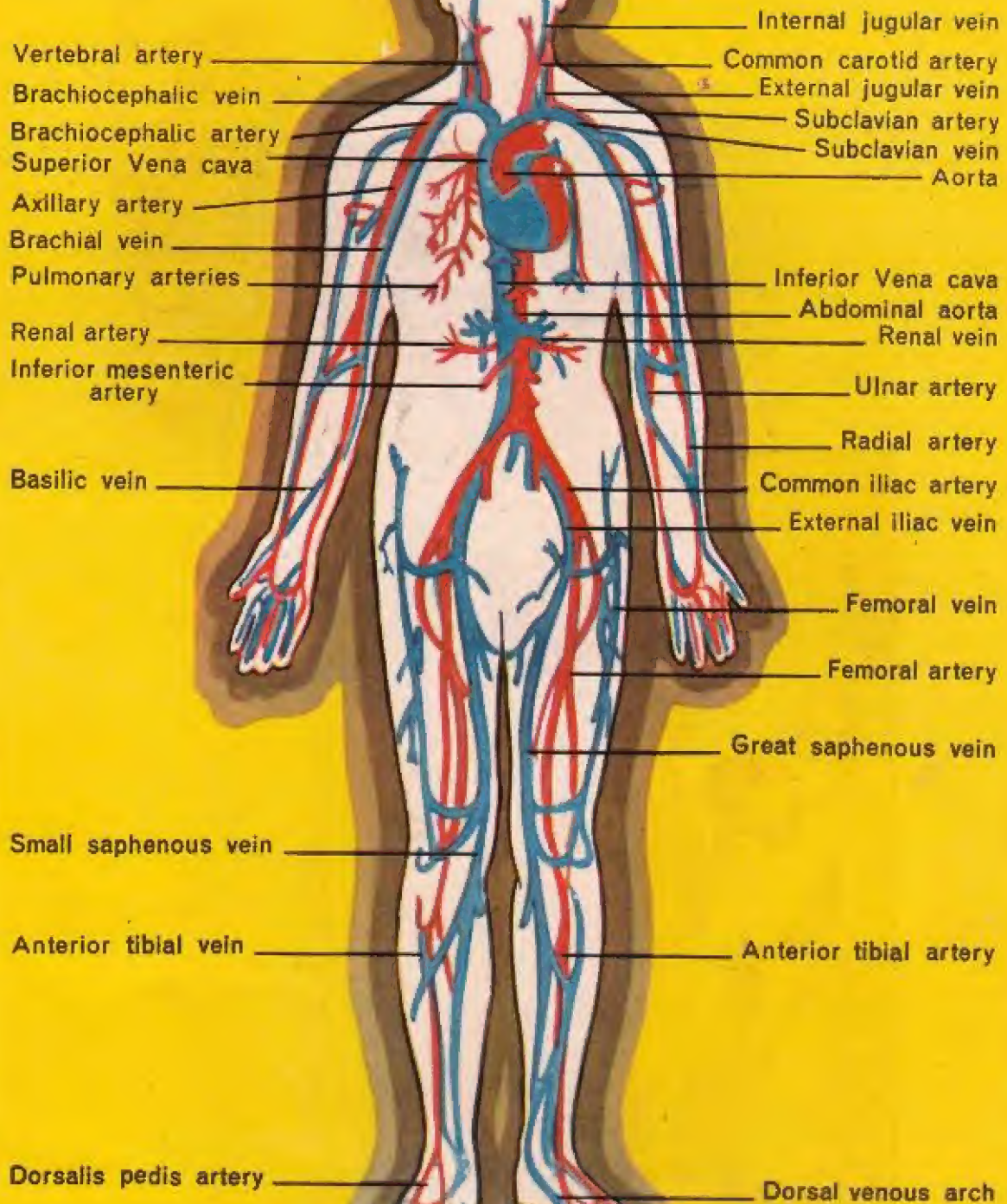

## THE HEART



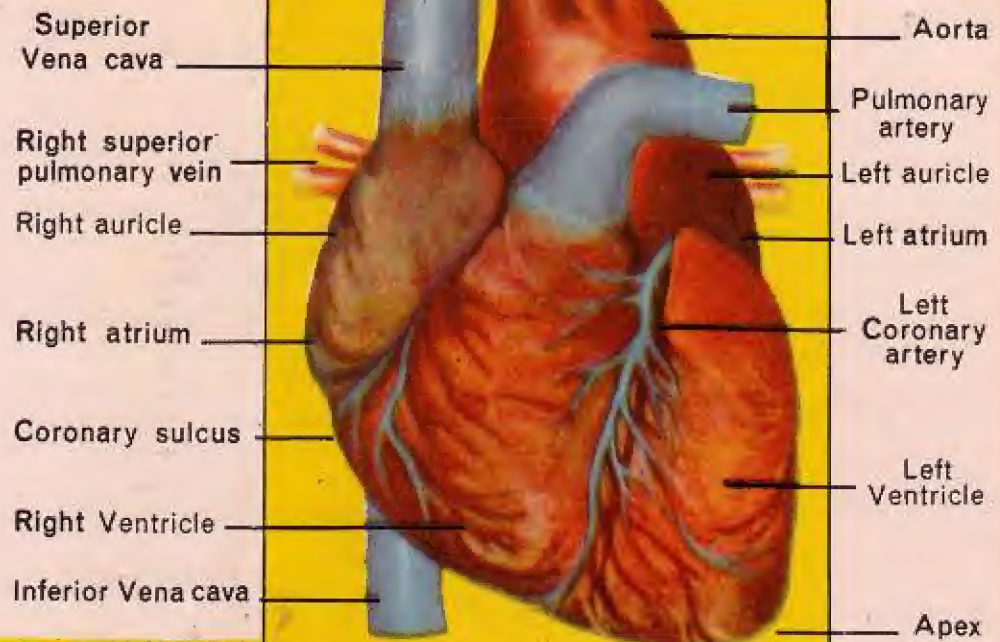

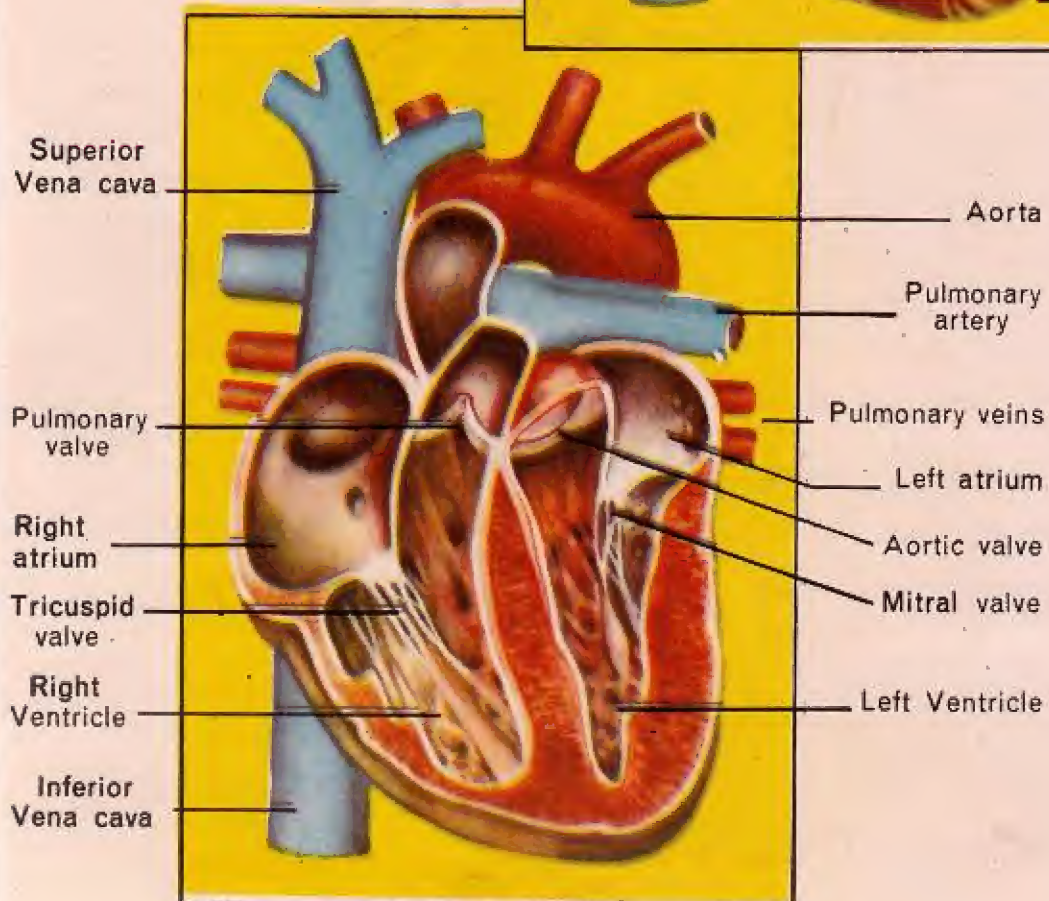

# RESPIRATORY SYSTEM

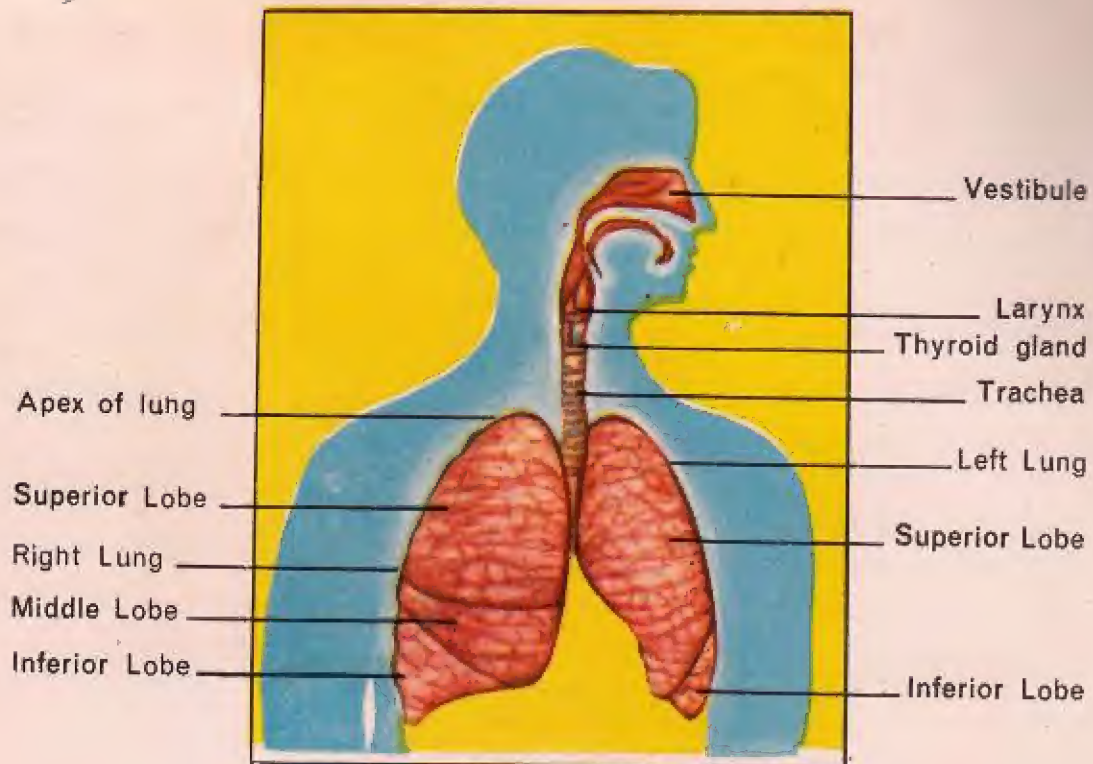

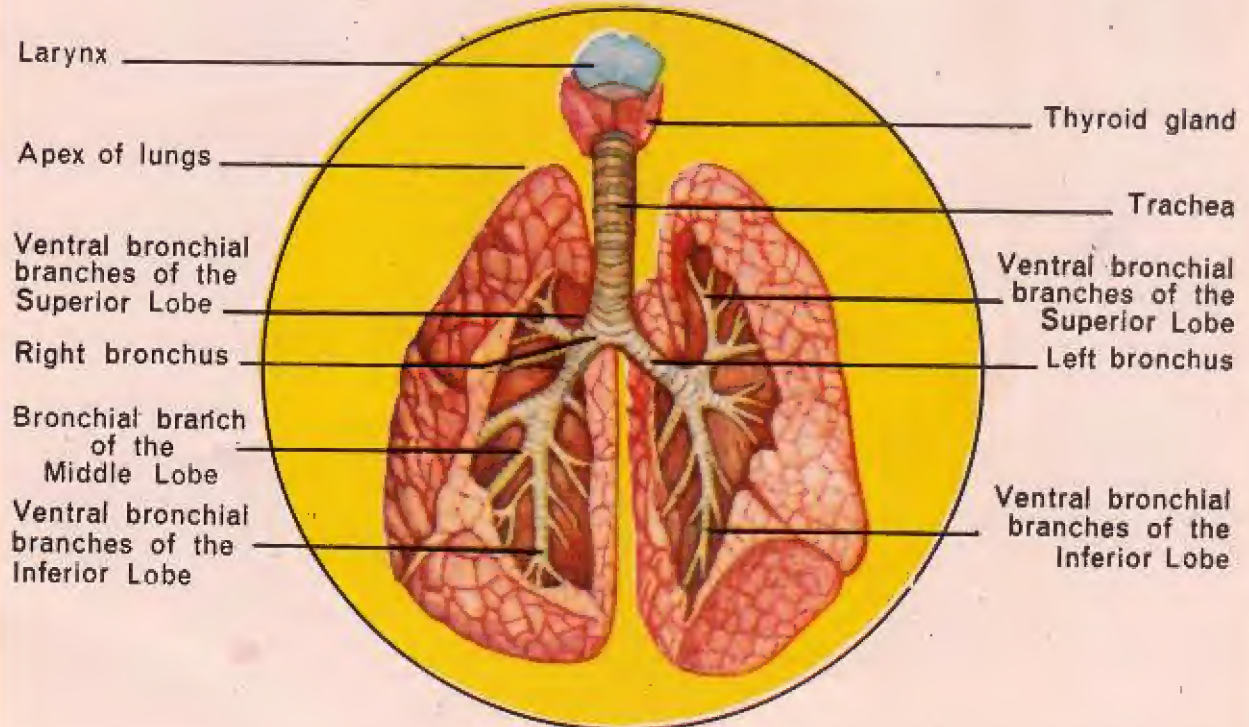

## L. S. Section of NOSE, MOUTH AND PHARYNX



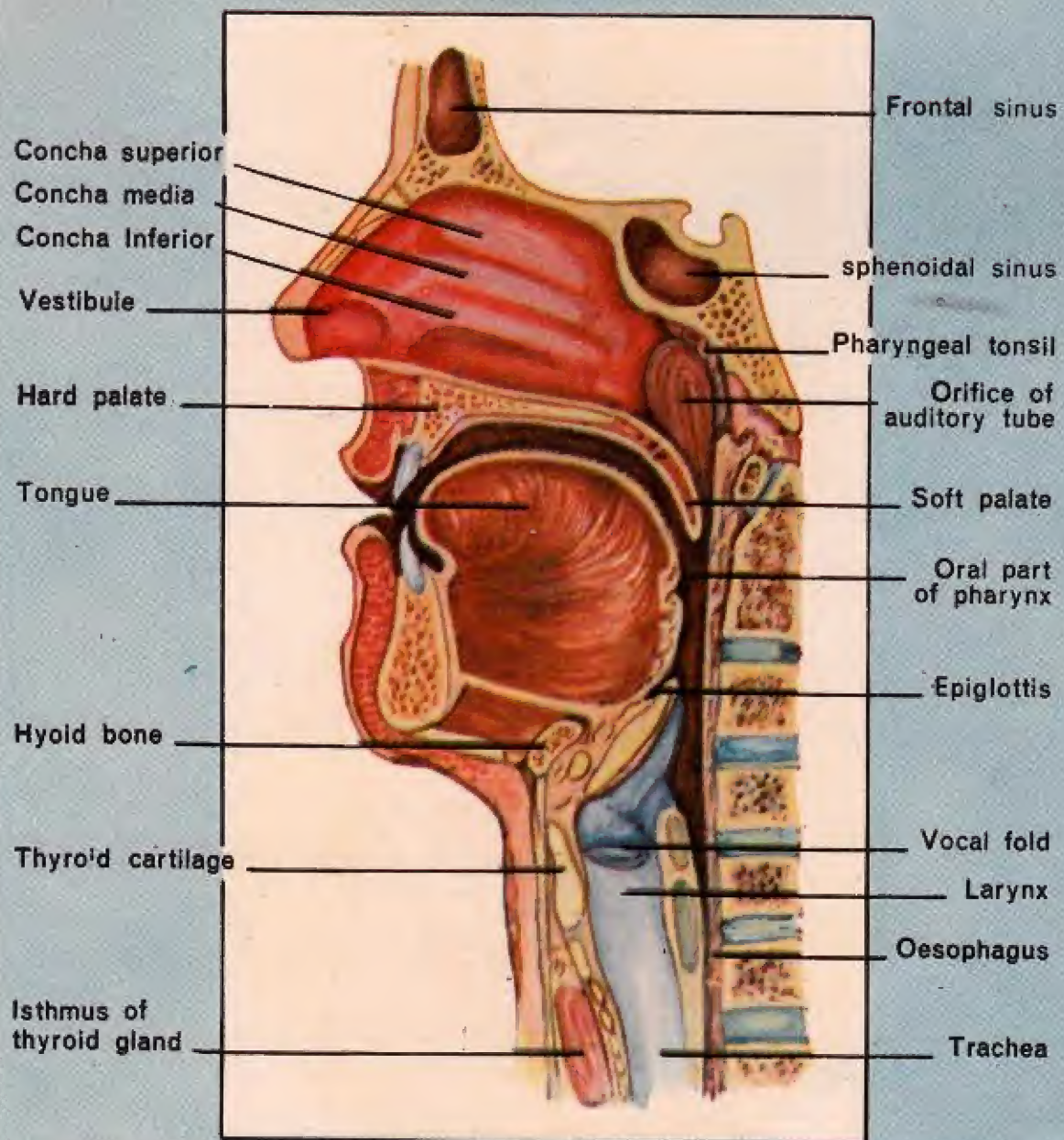

## DIGESTIVE SYSTEM



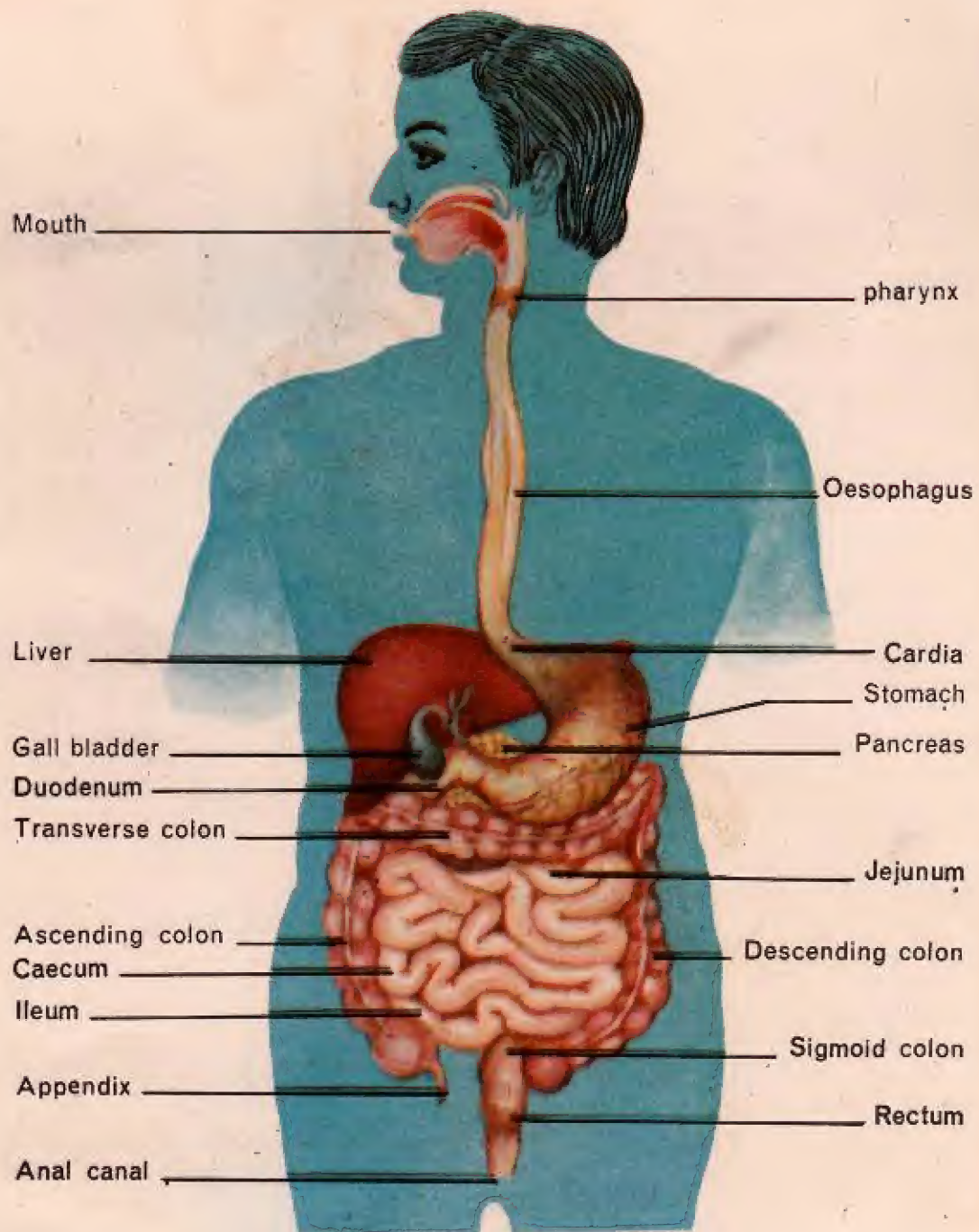

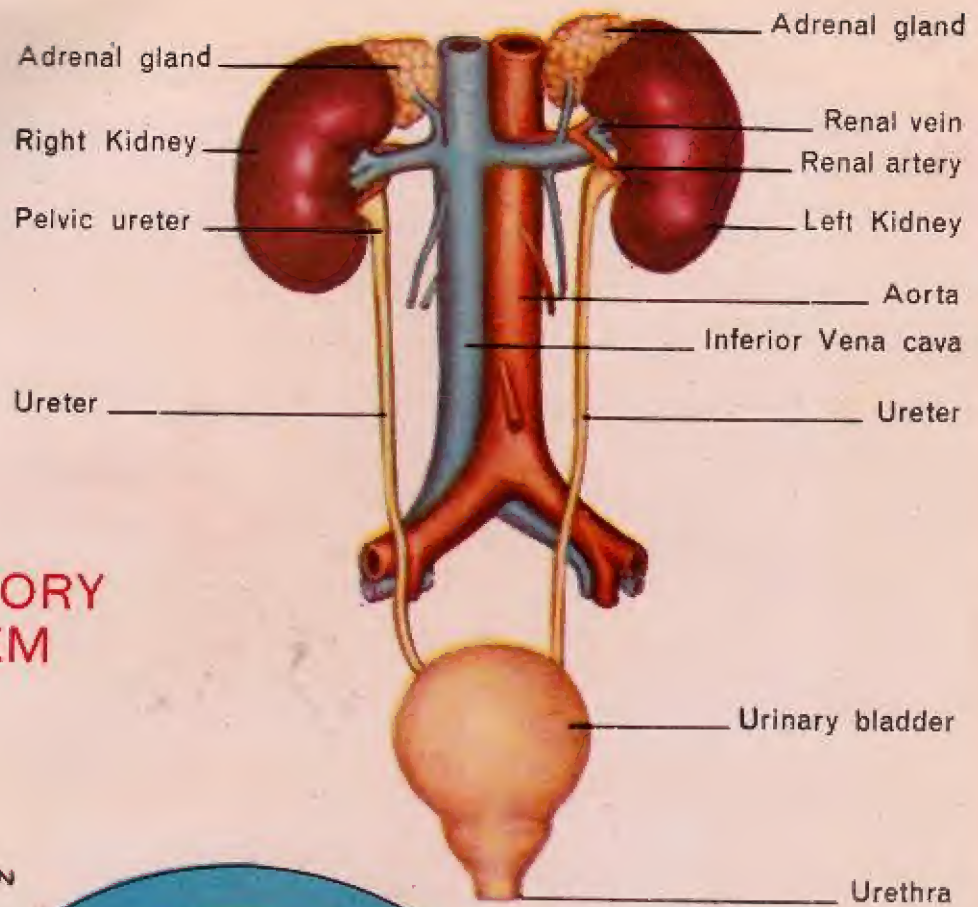

## EXCRETORY SYSTEM

### CROSS SECTION OF KIDNEY



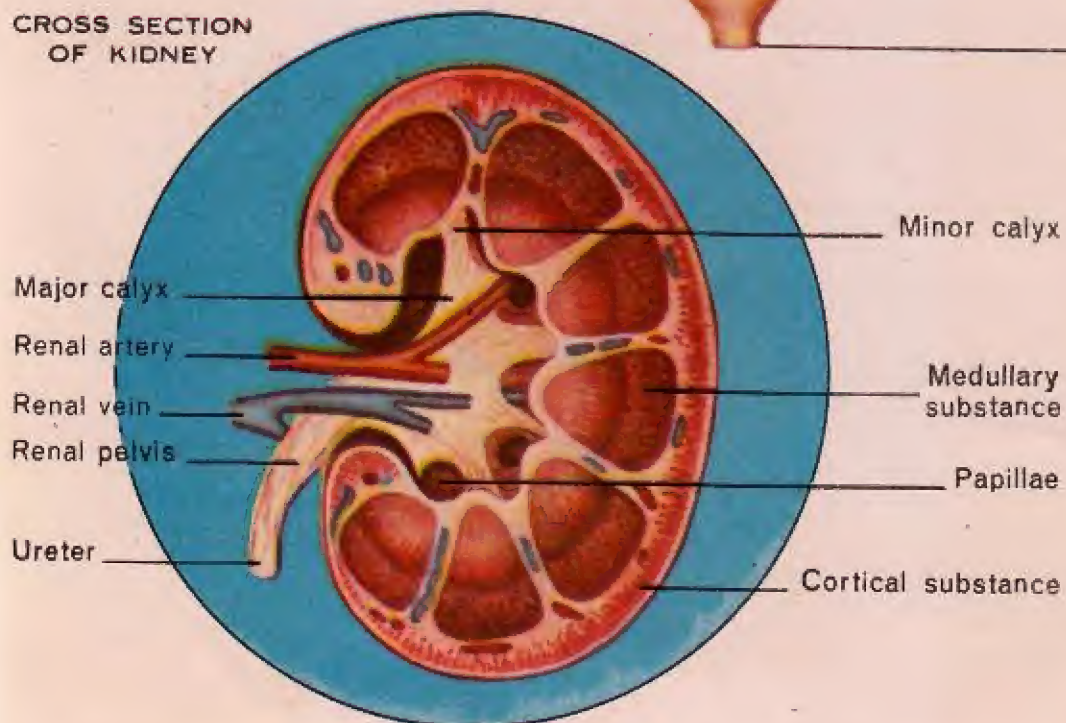

## SKIN ( HISTOPATHOLOGICAL SECTION )



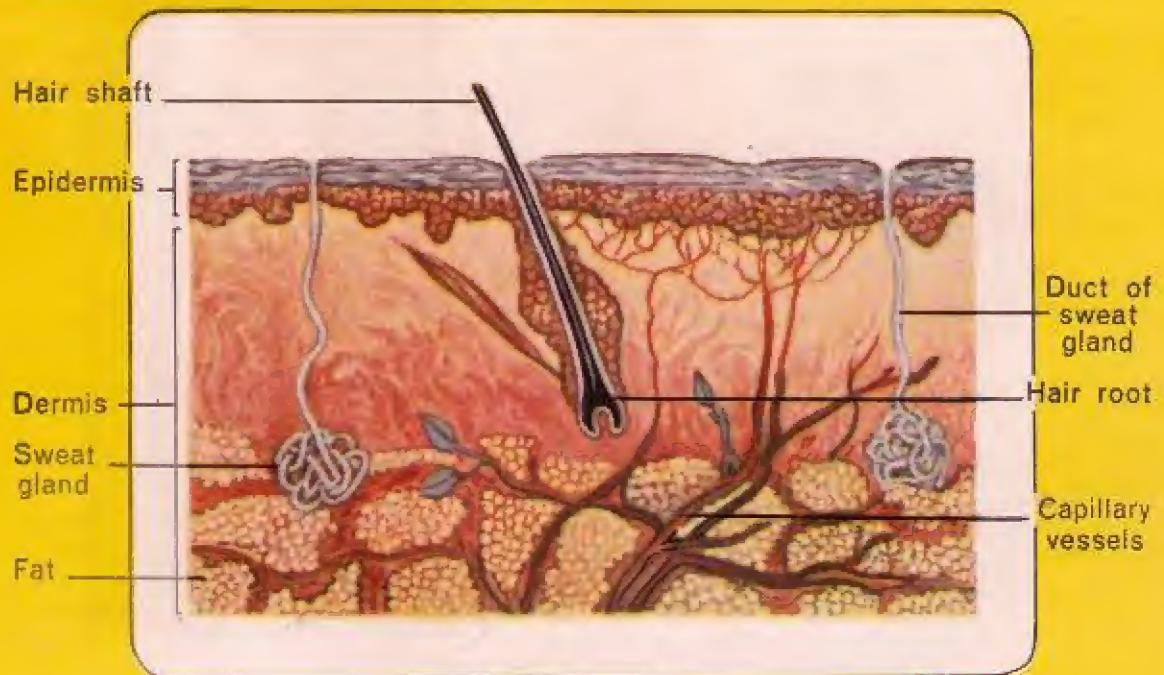

## HAIR



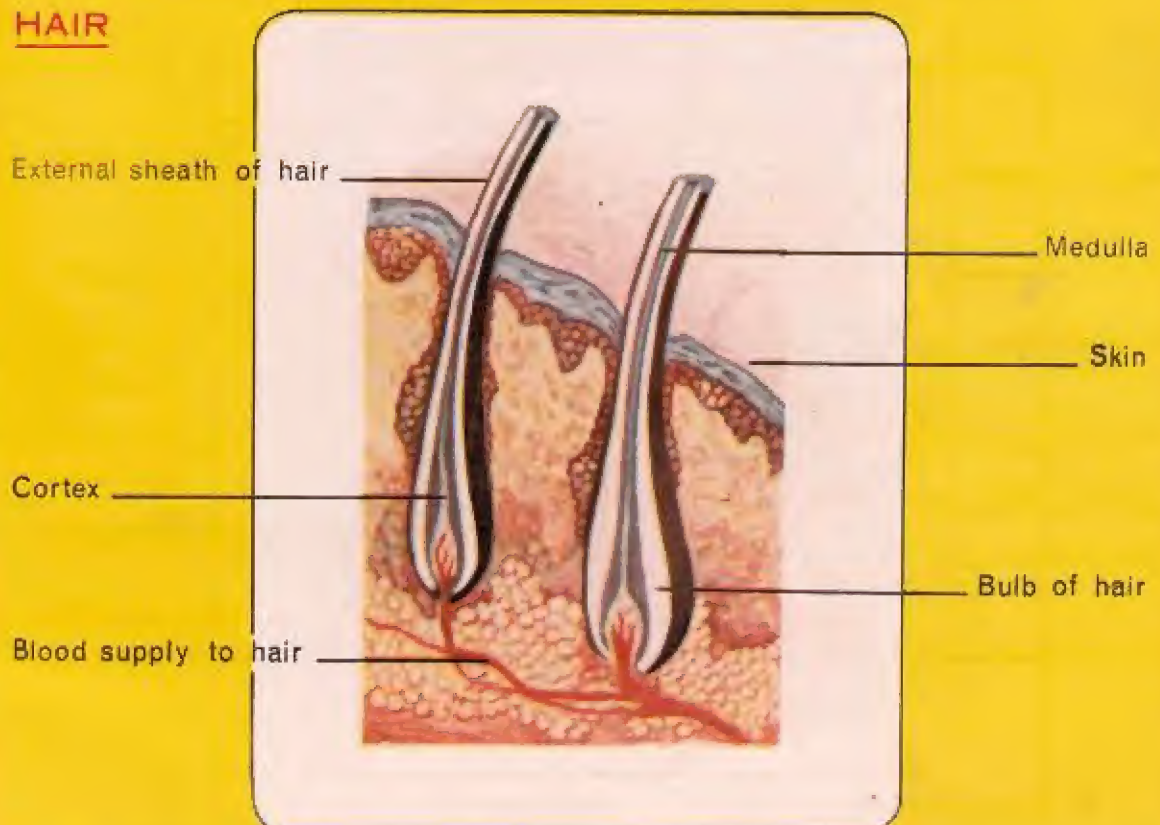

## TONGUE

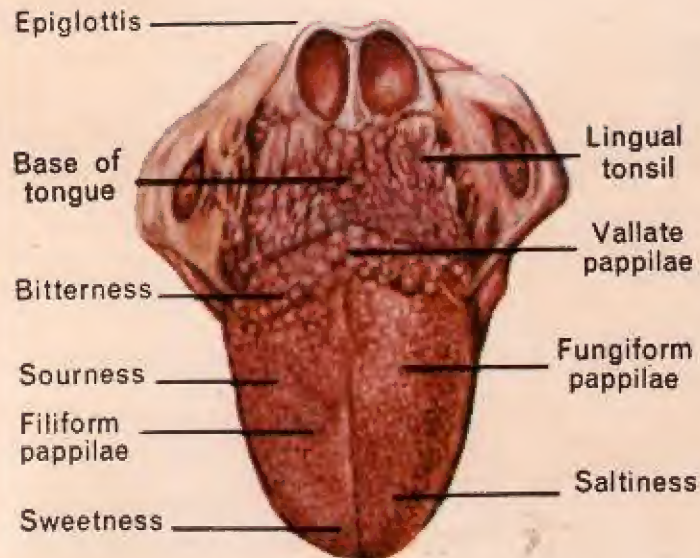

## TOOTH

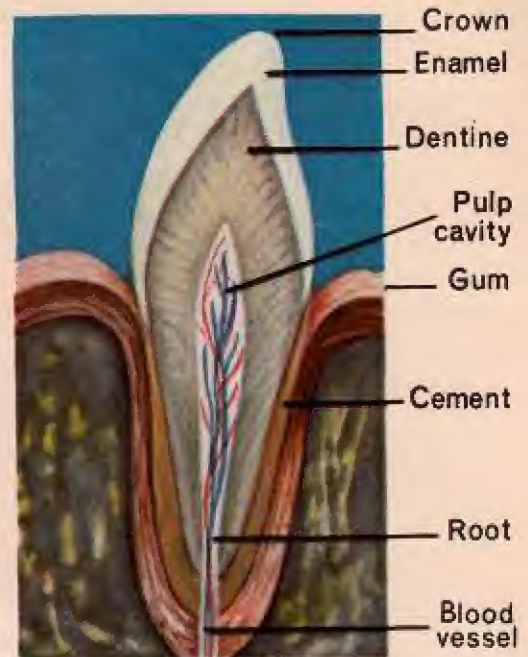

## PERMANENT TEETH



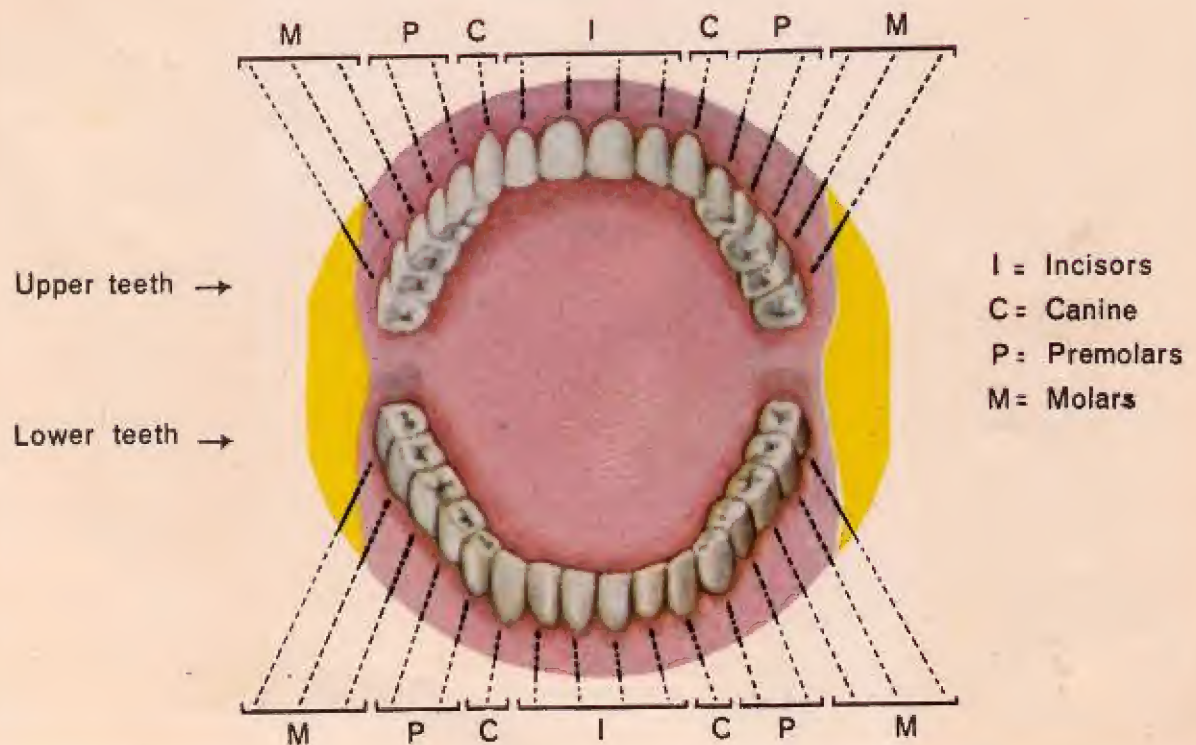

EYE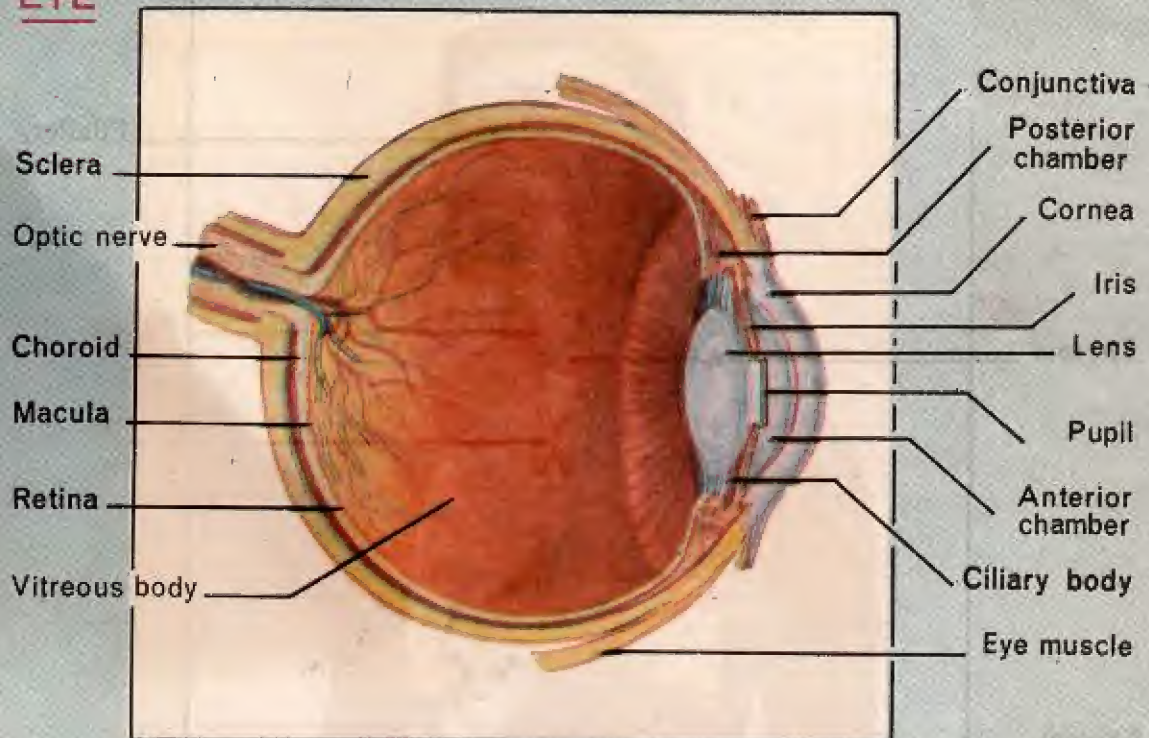 EAR

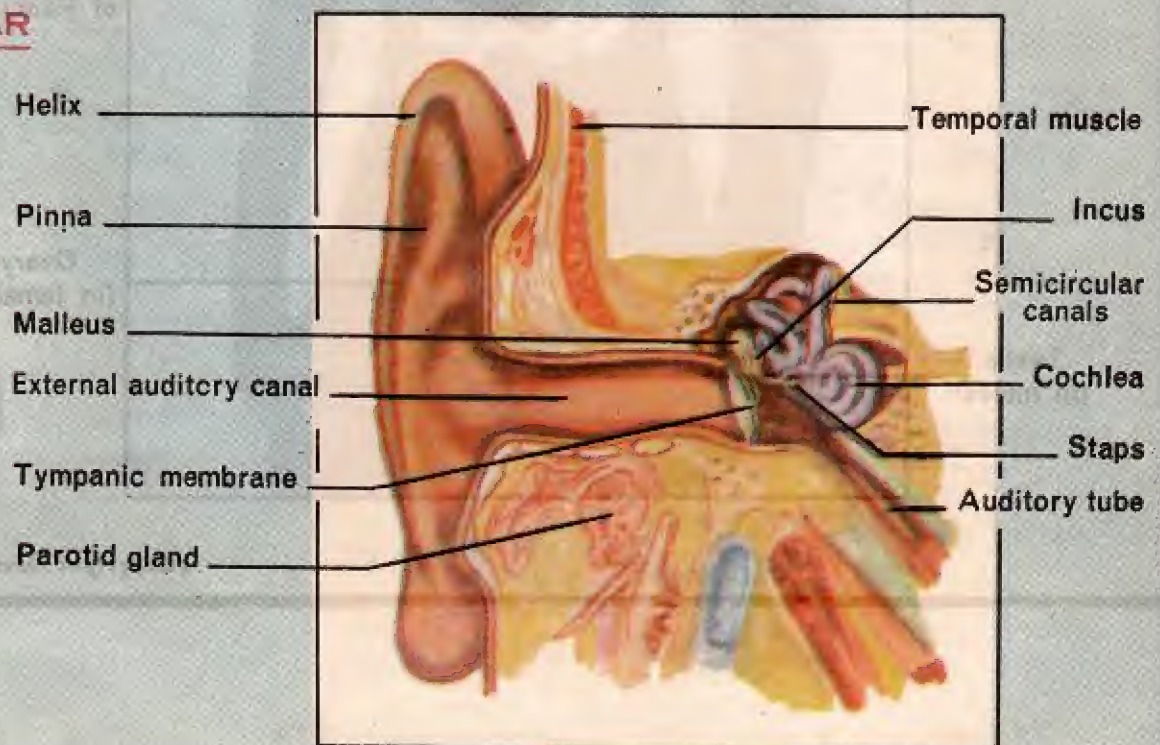

## ENDOCRINE GLANDS



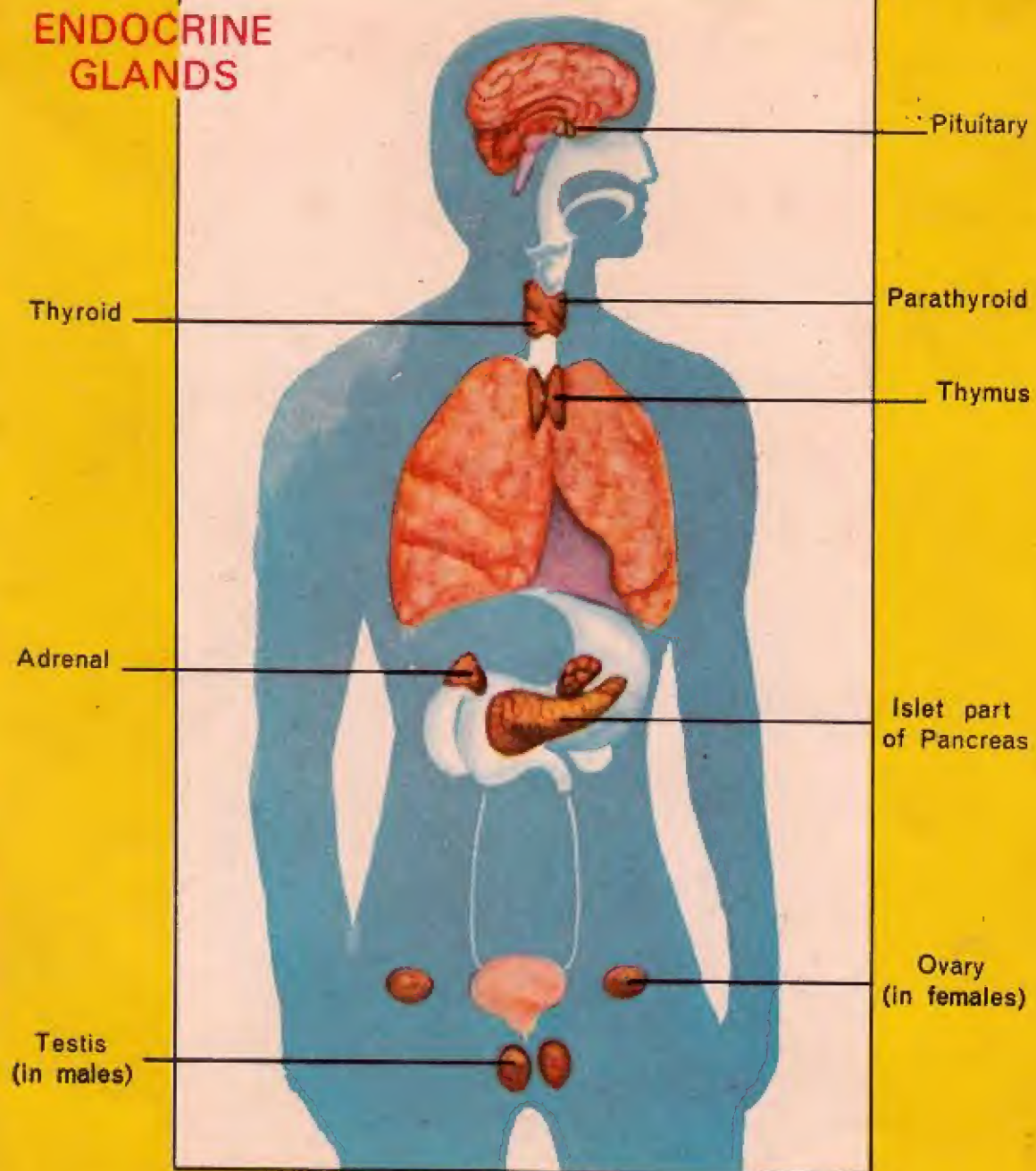

(Copyright reserved)